

Enzootic calcosinosis in horses grazing *Solanum glaucophyllum* in Argentina

Ernesto R. Odriozola, Alejandro M. Rodríguez, Juan F. Micheloud, Germán J. Cantón,¹ Rubén D. Caffarena, Eduardo J. Gimeno, José J. Bodega, Pedro Gardey, Fortunato B. Iseas, Federico Giannitti

Abstract. *Solanum glaucophyllum*, a toxic plant known for its calcinogenic effects, causes enzootic calcosinosis in ruminant and monogastric animals. We describe an outbreak of enzootic calcosinosis that occurred in a herd of 110 horses grazing pastureland heavily contaminated with *S. glaucophyllum* in Buenos Aires province, Argentina. Ten horses developed clinical signs, and 6 horses died. Clinical signs included abnormal gait (stiff-legged action, short strides), stiffness, thoracolumbar kyphosis, reluctance to move, wide stance, chronic weight loss, weakness, recumbency, and difficulty standing. Autopsy of 2 horses revealed severe mineralization of the aorta, pulmonary arteries, heart, and lungs, consistent with enzootic calcosinosis. Although horses usually have very selective grazing behavior, under food restriction conditions, they can ingest the toxic plants and can develop the disease. Enzootic calcosinosis should be considered as a differential diagnosis in horses grazing *S. glaucophyllum*-invaded pasturelands with compatible clinical signs and lesions.

Key words: Enzootic calcosinosis; equine; poisoning; *Solanum glaucophyllum*; toxic plants.

Enzootic calcosinosis (EC) refers to a group of diseases characterized by extensive mineral deposition in soft tissues, induced by ingestion of calcinogenic compounds present in certain toxic plants, mostly within the *Solanaceae* family. These plants contain glycosides that are biologically active analogues of vitamin D₃. The glycoside is hydrolyzed to release active 1,25-dihydroxycholecalciferol (vitamin D₃; calcitriol). Ingestion of these plants causes increased absorption of calcium and phosphorus from the intestine, chronic hypercalcemia and hyperphosphatemia, and soft tissue mineralization.^{12,17} Of the calcinogenic plants known to induce EC, *Solanum glaucophyllum* (waxyleaf nightshade, *duraznillo blanco*; formerly *S. malacoxylon*), a perennial shrub native to South America, is one of the most extensively studied.^{2,19} EC induced by this plant, locally referred to as *enteque seco*, causes considerable economic losses to the livestock industry.¹⁹

Other plants are well-recognized causes of EC worldwide,¹⁷ including *Nierembergia veitchii*¹⁶ and *Nierembergia rivularis* in South America,⁸ *Cestrum diurnum* in North America,^{7,11} *Trisetum flavescens* in Europe,^{1,6,10,18} and *Solanum torvum* in Oceania.¹³ All of these plants are within the *Solanaceae* family, except for *T. flavescens*, which is a grass in the family *Poaceae*.⁶

S. glaucophyllum is widely distributed in Argentina, Paraguay, Uruguay, and southern Brazil,¹² at altitudes of 0–600 m above sea level (<https://goo.gl/jEbRzT>). It is considered a marsh plant that grows in low wet areas that occasionally flood.¹⁴ Depending on environmental conditions, especially

precipitation, temperature, and humidity, *S. glaucophyllum* grows from spring to autumn. It is deciduous and may lose its leaves in the winter or during drought.¹⁴ *S. glaucophyllum* is not voluntarily ingested by livestock under normal circumstances. Because the toxic glycosides are contained mainly in the leaves,⁵ most cases of intoxication result from accidental ingestion of dry leaves admixed with forage after dry summers, when livestock graze almost exclusively on lower grasslands.^{12,14} Hay contaminated with calcinogenic plants constitutes another potential source of poisoning for horses and cattle.¹

EC is more frequent in ruminants and rare in monogastric species; however, natural cases have been reported in pigs³ and horses (Gimeno EJ, pers. comm., 2017). Given that vitamin D and its metabolites exist as glycosides in these plants, particularly as various fructoglucosides of variable molecular weight, ruminants are more susceptible to EC because

Instituto Nacional de Tecnología Agropecuaria, Balcarce (Odriozola, Cantón), Rauch (Rodríguez) and Salta (Micheloud), Argentina; Instituto Nacional de Investigación Agropecuaria, La Estanzuela, Colonia, Uruguay (Caffarena, Giannitti); Universidad Nacional de La Plata, Facultad de Ciencias Veterinarias, La Plata, Buenos Aires, Argentina (Gimeno); Veterinarian, Private Practice, Buenos Aires, Argentina (Bodega, Gardey, Iseas); and Veterinary Population Medicine Department, College of Veterinary Medicine, University of Minnesota, Saint Paul, MN (Giannitti).

¹Corresponding author: Germán J. Cantón, Instituto Nacional de Tecnología Agropecuaria, Ruta Nacional 226, Km 73.5, Balcarce, Buenos Aires, 7620, Argentina. canton.german@inta.gob.ar

glycosidases in ruminal fluid hydrolyze the glycosides and enhance vitamin D activity, presumably by increasing their bioavailability and absorption from the gastrointestinal tract. Consequently, monogastric species are generally less susceptible to intoxication, except for rabbits.²⁰ EC has been reproduced experimentally in ruminants, pigs, rabbits, rats, and guinea pigs.^{16,20}

Prolonged ingestion of *S. glaucophyllum* causes chronic hypercalcemia as a result of the increased consumption of glycosides of vitamin D₃.^{12,17} Based on the pleiotropic physiological role of vitamin D in classical target tissues, as well as evidence of the extraskelatal effects of calcitriol,⁴ it is evident that the pathogenesis of EC is highly complex. Experimental studies performed in different animal models that administered ground leaves of *S. glaucophyllum* orally or intraruminally have shown changes in cell proliferation, differentiation, and apoptosis in the aorta and lungs,¹⁵ skin,⁹ thymus, lymph nodes, and spleen (Fontana PA, et al. Structural and functional changes in organs and cells of the immune system in *Solanum glaucophyllum* intoxicated heifers. Proc 7th Intern Symp Poisonous Plants; June 2005; Logan, UT. Available from: <https://goo.gl/6uMxYL>).²⁰ In horses, EC has been associated primarily with the ingestion of *T. flavescens* in Europe,^{1,10,18} and less frequently with *C. diurnum* in the United States.¹¹ EC has occurred in horses after grazing calcinogenic plants,¹⁰ and also after ingestion of calcinogenic plants present in hay.¹ Clinical signs include weight loss, lameness, disturbances of movement, kyphosis, pain on palpation of the flexor tendons and suspensory ligaments, polyuria, and recurrent colic.^{1,10-12} Reports describing EC in horses are scarce in the literature, and none of them involve ingestion of *S. glaucophyllum*, to our knowledge.

We describe herein cases of EC in horses in Argentina, caused by the ingestion of *S. glaucophyllum*. The outbreak occurred during the late winter and early spring of 2009 at a ~300-hectare farm located in Lezama department, Buenos Aires province, Argentina (35° 52' 21.30" S, 57° 53' 50.06" W). The farm was in a plain area 14 m above sea level, and was divided into 30 hectares of lower natural pasturelands that were heavily populated by *S. glaucophyllum*, and 270 hectares of higher quality pasture. The 30 hectares of natural pastureland were continuously grazed exclusively by a herd of 110 mixed-breed adult horses year-round.

The first clinically affected animal was detected in August 2009. Subsequently, over a period of ~60 d, 9 more horses developed clinical disease (morbidity = 9%), 6 of which died (mortality = 5%). Clinical signs were slowly progressive and included abnormal gait (stiff-legged action, short strides), stiffness, thoracolumbar kyphosis, reluctance to move, wide stance, chronic weight loss, weakness, recumbency for extended periods of time, and difficulty standing without assistance. Veterinary pathologists visited the farm in October; 4 affected animals were still symptomatic. One of these horses, a 2-y-old mixed-breed gelding (case A) that was in poor body condition and had pale mucous membranes, was

ethanized for postmortem examination. A second horse, a 4-y-old gelding (case B) that had died the day before, was also autopsied.

Autopsy findings were similar in both cases. Major arteries including the thoracic aorta and pulmonary arteries, had diffusely rigid walls with marked loss of elasticity, and were variably thickened and expanded by extensive, coalescing, irregular, variably sized, rough-surfaced, firm-to-hard, white, chalky, gritty (mineralized) intramural plaques and coalescing nodules that narrowed the vascular lumens, and were most notable from the luminal (endothelial) surface (Fig. 1). The aortic semilunar valves were moderately thickened and had lost their normal elasticity because of fibrosis, which may have resulted from valvular insufficiency secondary to the abovementioned aortic lesions. There were ~500 mL of clear amber fluid within the abdominal cavities. The caudodorsal aspects of the caudal lung lobes failed to collapse. No other remarkable lesions were seen at postmortem examination; however, the vertebral column and spinal cord were not examined. The parathyroid glands were undetectable grossly.

Several tissues, including aorta, heart, lung, liver, spleen, brain, pancreas, thyroid gland, kidney, superficial digital flexor tendon and skeletal muscle from case A, and heart/pulmonary artery from case B, were fixed in 10% neutral-buffered formalin, routinely processed and embedded in paraffin, sectioned at 4–5 µm, and stained with hematoxylin and eosin (H&E) for histologic examination. Selected sections of aorta/pulmonary artery and heart from both cases, and lung from case A were also stained with Von Kossa (VK) stain. Histologically, the heart of both horses had random multifocal cartilaginous metaplasia and mineralization in the myocardium; branches of the coronary arteries had hypertrophy and hyperplasia of medial smooth muscle cells, and intimal and medial mineralization. There were extensive mineral deposits in the tunica intima and media of the aorta and pulmonary arteries, with accompanying subendothelial intimal proliferation and fibroplasia (Fig. 2). Additionally, in case A there was mineralization of bronchial and bronchiolar cartilage (Fig. 3). In sections of tendon, there was multifocal cartilaginous metaplasia of tenocytes, and mineralization of the collagenous matrix, as well as multifocal subendothelial intimal proliferation and segmental medial mineralization of medium-sized arterioles (Fig. 4). There also was multifocal subendothelial mineralization in a branch of the splenic artery. There was inconspicuous multifocal mineralization in the renal cortical interstitium and tubular basement membranes. Mineral deposits were visible with both H&E and VK stains. No lesions were evident in the other tissues examined histologically.

EC induced by ingestion of *S. glaucophyllum* was diagnosed based on the history of exposure and ingestion of the plant over a period of several months, clinical signs, and gross and microscopic pathologic findings. The spring of 2008 and summer and autumn of 2009 had been unusually



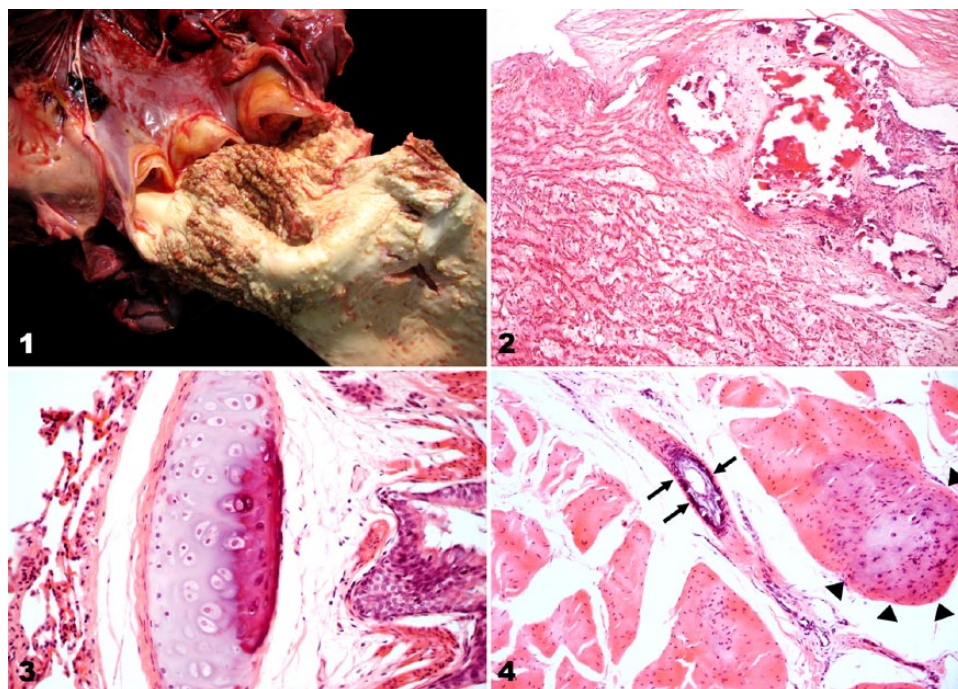

Figures 1–4. Lesions of enzootic calcinosis in horse A, caused by ingestion of *Solanum glaucophyllum*.

Figure 1. Extensive rough-surfaced mineralized plaques and coalescing nodules narrow the lumen of the root of the aorta. The aortic semilunar valves are thickened and opaque.

Figure 2. Severe aortic intimal and subintimal mineralization and fibroplasia, with extension to the tunica media. H&E.

Figure 3. Mineralization of the hyaline cartilage of a bronchiole. H&E.

Figure 4. Digital flexor tendon, focal area of cartilaginous metaplasia of tenocytes and increased basophilia of the cartilaginous matrix (arrowheads), and segmental and circumferential medial mineralization of an arteriole (arrows). H&E.

dry in this region. The accumulated rainfall in these periods was 27, 184, and 124 mm, respectively. The historical averages are 221, 300, and 186 mm, respectively (National Meteorological Service, Argentina). The low rainfall may have resulted in a reduction in available forage, thus, forcing the horses either to graze *S. glaucophyllum*, which is uncommon when horses have access to other feed sources, or favored accidental ingestion of defoliated *S. glaucophyllum* leaves with the underlying grasses. Clinical signs and lesions in these horses were comparable to those of *T. flavescens* intoxication in this species.¹

Acknowledgments

We thank Tania Lischinsky and Maria Kiki Poso for technical assistance with the histochemical stains.

Declaration of conflicting interests

The authors declared no potential conflicts of interest with respect to the research, authorship, and/or publication of this article.

Funding

The authors received financial support from the Project PNSA-1115054 of INTA for their research and/or authorship of this article.

References

1. Bockisch F, et al. Goldhafer-intoxikation bei pferde: wie sicher ist die heuqualität von extensive standorten? [Yellow oat grass intoxication in horses: pitfalls by producing hay from extensive landscapes? A case report]. *Tierarztl Prax Ausg G Grosstiere Nutztiere* 2015;43:296–304. German.
2. Boland RL. *Solanum malacoxylon*: a toxic plant which affects animal calcium metabolism. *Biomed Environ Sci* 1988;1:414–423.
3. Campero CM, Odriozola E. A case of *Solanum malacoxylon* toxicity in pigs. *Vet Hum Toxicol* 1990;32:238–239.
4. Christakos S, et al. Vitamin D: metabolism, molecular mechanism of action, and pleiotropic effects. *Physiol Rev* 2016;96:365–408.
5. Corradino RA, Wasserman RH. 1,25-Dihydroxycholecalciferol-like activity of *Solanum malacoxylon* extract on calcium transport. *Nature* 1974;252:716–718.
6. Dirksen G, et al. Über eine enzootische kalzinose beim rind. 7. Nachweis der kalzinogenen wirkung von Goldhafer (*Trisetum flavescens* (L) PB) [Enzootic calcinosis in cattle. VII. Demonstration of calcinogenic activity of *Trisetum flavescens* in ruminants]. *Dtsch Tierarztl Wochenschr* 1974;81:1–5. German.
7. Durand R, et al. Intoxication in cattle from *Cestrum diurnum*. *Vet Hum Toxicol* 1999;41:26–27.
8. García y Santos C, et al. Enzootic calcinosis caused by *Nierembergia rivularis* in sheep. *J Vet Diagn Invest* 2012;24:423–426.

9. Gimeno EJ, et al. Effects of plant induced hypervitaminosis D on cutaneous structure, cell differentiation and cell proliferation in cattle. *J Vet Med A Physiol Pathol Clin Med* 2000;47:201–211.
10. Grabner A, et al. Enzootische kalzinose beim pferd [Enzootic calcinosis in the horse]. *Tierarztl Prax Suppl* 1985;1:84–93. German.
11. Krook L, et al. Hypercalcemia and calcinosis in Florida horses: implication of the shrub, *Cestrum diurnum*, as the causative agent. *Cornell Vet* 1975;65:26–56.
12. Mello JR. Calcinosis-calcinogenic plants. *Toxicon* 2003;41:1–12.
13. Morris KLM. Plant induced calcinosis. *Vet Hum Toxicol* 1978;24:34–48.
14. Okada EA, et al. *Solanum malacoxylon* Sendtner: a toxic plant in Argentina. *Econ Bot* 1977;31:225–236.
15. Portiansky EL, et al. Collagenous and elastic system fibres in the aorta of cattle poisoned by *Solanum glaucophyllum*. *Vet Rec* 2002;150:42–45.
16. Riet-Correa F, et al. Enzootic calcinosis in sheep. Experimental reproduction with *Nierembergia veitchii* (*Solanaceae*). *Pesq Vet Bras* 1993;13:21–24.
17. Rosol TJ, Gröne A. Endocrine glands. In: Maxie MG, ed. Jubb, Kennedy, and Palmer's Pathology of Domestic Animals. 6th ed. Vol. 3. Philadelphia, PA: Saunders, 2016:269–357.
18. Wlaschitz S, et al. Goldhafer induzierte enzootische kalzinose bei pferden in der österreichischen Dachstein-Tauern-region [Yellow oat grass-induced enzootic calcinosis in horses from the Austrian Dachstein-Tauern Region]. *Wien Tierarztl Mschr* 2006;93:253–258. German.
19. Worker NA, Carrillo BJ. “Enteque seco”, calcification and wasting in grazing animals in the Argentine. *Nature* 1967;215:72–74.
20. Zanuzzi CN, et al. Effects of *Solanum glaucophyllum* toxicity in the cell proliferation and death rates in the small and large intestine of rabbits. *Res Vet Sci* 2012;93:336–342.